## **CASE REPORT**

# Wrist Arthrodesis in Rheumatoid Arthritis by Parallel K Wires and Ulna Autograft: A Case Report

Govindarajan Hemanthakumar<sup>1</sup>, Muthu Sathish<sup>2</sup>, Naganathan Muthalagan<sup>3</sup>

## **A**BSTRACT

Case description: Nowadays, management of end-stage rheumatoid wrist remains controversial between fusion and arthroplasty. We present a simple method of rheumatoid wrist fusion in a 56-year-old woman, using parallel Kirschner (K) wires and local ulna graft. Wrist fusion was achieved at 8 weeks, while implants are removed a month later without any complications in the immediate or late postoperative period.

**Conclusion:** Management of end-stage rheumatoid wrist with parallel wires remains a simple, versatile, and reliable method to achieve wrist fusion without any complication due to hardware or the disease by itself.

Keywords: Kirschner wire fusion, Rheumatoid arthritis, Rheumatoid wrist, Total wrist arthrodesis, Wrist fusion.

Journal of Orthopedics and Joint Surgery (2020): 10.5005/jp-journals-10079-1011

#### Introduction

Total arthrodesis of the wrist is a reliable and gold standard method of management of end-stage arthritis in rheumatoid wrist resulting in a pain-free and functional hand. Various techniques of total arthrodesis of the wrist have been described, among which the most commonly used is a combination of bone grafting and internal fixation. Some authors have advocated arthrodesis without a bone graft, whereas others recommended the bone graft. Various fixation devices have also been reported, including K wires or Steinmann pins, A,7-10 staples, screws, and compression plates. However, the rate of successful fusion and the incidence of complications have varied greatly.

Consent was obtained for the publication of the case details without revealing the identity of the patient.

# CASE DESCRIPTION

A 56-year-old right-hand-dominant woman presented to us with deformity in the left wrist since 18 months following native treatment to a fall at home. She is a known case of rheumatoid arthritis on regular medication with disease modifying anti rheumatic drugs (DMARDS) for the past 3 years. No other medical comorbidities were noted. Initial evaluation with radiographs was performed as shown in Figure 1, showing loss of wrist joint space with degenerative changes and subluxation with collapse of the proximal row of carpal bones to the impaction of the radius and ulna. Carpal height ratio has reduced significantly. We further evaluated the case with magnetic resonance imaging (MRI) as shown in Figure 1 to know the bony changes in the carpal bone to the impaction and to know the extent of degeneration in the articular cartilage. We planned for radiocarpal fusion with a parallel K-wire technique with available graft from the distal ulna resection.

The procedure was done under regional anesthesia under tourniquet control with the patient in a supine position. A dorsal skin incision was placed to divide the extensor retinaculum between the third and fourth compartments. Common extensor tendons were retracted ulnarward, and extensor pollicis longus tendon was retracted radially to expose the dorsal aspects of the distal radius, carpal bones, and metacarpal bases. Dorsal capsuloligamentous

<sup>1,3</sup>Institute of Orthopaedics and Traumatology, Rajiv Gandhi Government General Hospital, Chennai, Tamil Nadu, India

<sup>2</sup>Government Hospital, Velayuthampalayam, Karur, Tamil Nadu, India

Corresponding Author: Muthu Sathish, Government Hospital, Velayuthampalayam, Karur, Tamil Nadu, India, Phone: +91 9600856806, e-mail: drsathishmuthu@gmail.com

**How to cite this article:** Hemanthakumar G, Sathish M, Muthalagan N. Wrist Arthrodesis in Rheumatoid Arthritis by Parallel K Wires and Ulna Autograft: A Case Report. J Orth Joint Surg 2020;2(1):38–40.

Source of support: Nil
Conflict of interest: None

structures were erased by sharp dissection, and distal 2.5 cm of the ulna is resected. Articular surfaces were denuded of cartilage. Two 2.0-mm K wires were inserted through the second and third web spaces and brought percutaneously as shown in Figure 2. Ulna autograft was placed in a position between the radiocarpal raw bone ends and stabilized with K wires being driven backward with a mallet into the medullary canal of the radius. Morcellized graft was placed between the proximal carpal bones. K wires were advanced proximally just short of radial neck and recessed into the shaft of the metacarpal bones with a nail punch as shown in Figure 3. An oblique was introduced from the radial end to hold the fifth metacarpal base to increase the stability of the construct.

Since there is no definite consensus on the ideal position of the nondominant wrist in rheumatoid arthritis, we placed it in the intended alignment of 10° of dorsiflexion by bending the wire at the wrist level after being introduced into the bone. The capsuloligamentous structures were sutured and extensor retinaculum repaired. A below elbow cast was applied for 4 weeks. The oblique wire was removed at 6-week postoperative period as shown in Figure 4. Union was achieved at 8 weeks, and parallel wires were removed at 3-month postoperative period. An outcome analysis was done based on time to fusion, relief of pain with grip hold, and complications in the postoperative period. The patient has pain-free day-to-day activities wrist without affecting the grip strength and no implant-related or procedure-related

<sup>©</sup> The Author(s). 2020 Open Access This article is distributed under the terms of the Creative Commons Attribution 4.0 International License (https://creativecommons. org/licenses/by-nc/4.0/), which permits unrestricted use, distribution, and non-commercial reproduction in any medium, provided you give appropriate credit to the original author(s) and the source, provide a link to the Creative Commons license, and indicate if changes were made. The Creative Commons Public Domain Dedication waiver (http://creativecommons.org/publicdomain/zero/1.0/) applies to the data made available in this article, unless otherwise stated.

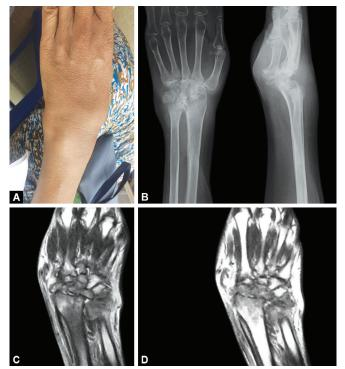

**Figs 1A to D:** (A) Clinical picture of the deformed wrist; (B) Preoperative radiograph; (C and D) MRI images with loss of signal intensity in the proximal row carpal bones

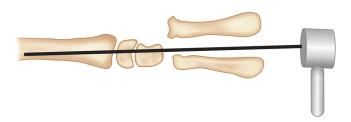

**Fig. 3:** K wire being driven back with a mallet through the ulna autograft and into the medullary canal of the radius

complications noted in the postoperative period till the latest follow-up at 2 years as shown in Figure 4.

### Discussion

Irrespective of the method of fusion employed, any method that offers good apposition with stability at the fusion site and relief of pain is acceptable. The major problems with the rheumatoid wrist arthritis are thinned skin and atropic bone. Plate fixation will leave the implant prominent on the fragile skin, and removal becomes a necessary most of the times. Reported complications with similar procedures were nonunion of the fusion site, wound-related problems, neuroma formation, and painful retained hardware. Median nerve compression was as a complication with the intramedullary fixation caused by the volar edge of the distal end of radius during the correction of the subluxation of carpus. We did not encounter any of those in our case.

The ideal position for wrist arthrodesis is not clear. Clayton recommended a neutral position with about 10° ulna deviation. Larsson, however, reported slight extension, and ulna deviation



Fig. 2: Initial direction of entry of the K wire through the carpal bones into the intermetacarpal web space

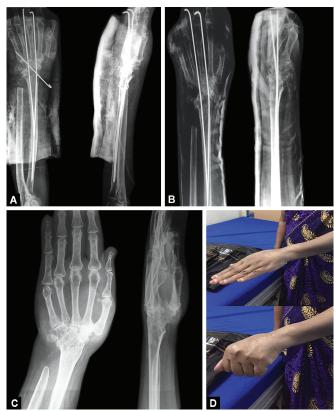

Figs 4A to D: (A) Immediate postoperative radiograph; (B) Follow-up radiograph at 6 weeks after removal of oblique wire; (C) Final follow-up radiograph at 2 years with complete fusion of radiocarpal joint; (D) Clinical outcome with good power grip function

increased the grip strength.<sup>15</sup> On the contrary, Hinds et al. said that the position of fusion did not affect the grip strength or satisfaction.<sup>11</sup> In our case, the position of the wrist could be changed by different degrees by bending the K wires after they had been introduced into the bone (Fig. 3). A similar technique was reported by Lee and Carroll.<sup>8</sup> They described the combination of an intramedullary Rush pin and an iliac crest bone graft. They used a 3/32 Rush pin instead of K wires.

Residual pain at the carpometacarpal joint after fusion of the radiocarpal joint has been reported,<sup>13</sup> and we avoided it by placing the wires subcutaneously in the web space not disturbing the carpometacarpal joint. We aimed at radiocarpal fusion and to preserve the articulation of the distal row of carpal bones to metacarpal heads, hence, we did not place the wire within the

metacarpal or violate the carpometacarpal joint. To increase the construct stability and to prevent the wire slippage, we placed an oblique wire from radial styloid to fifth metacarpal head. Our patient did not complain of residual pain at the carpometacarpal joints. Prolonged external immobilization often leads to stiffness of fingers in rheumatoid arthritis; hence, we removed the immobilization by 4 weeks.

Although total wrist arthroplasty may be a more appealing treatment for the severely destroyed rheumatoid wrist, function may not be significantly better than for arthrodesis, and current evidence does not support the widespread implementation of this procedure. 16-18

## Conclusion

The major advantage of this method of wrist fusion by parallel K wires lies in its simplicity and prevention of the morbidity from iliac crest graft harvesting using local ulna autograft. Hardware-related complications are not encountered as in plating since wires were removed after union is achieved.

## REFERENCES

- Toma CD, Machacek P, Bitzan P, et al. Fusion of the wrist in rheumatoid arthritis. J Bone Joint Surg 2007;89(12):1620–1626. DOI: 10.1302/0301-620X.89B12.18880.
- Sargazi N, Philpott M, Malik A, et al. Ulna autograft for wrist arthrodesis: a novel approach in failed wrist arthroplasty. Open Orthop J 2017;11:768–776. DOI: 10.2174/1874325001711010768.
- Herren DB, Nagy L, Campbell DA. Osteosynthesis in the hand: current concepts. FESSH Instructional Course 2008. Basel: Karger; 2008; pp 99–106.
- Carroll RE, Dick HM. Arthrodesis of the wrist for rheumatoid arthritis.
   J Bone Joint Surg 1971;53A:1365–1369. DOI: 10.2106/00004623-197153070-00012.
- Clayton ML. Surgical treatment at the wrist in rheumatoid arthritis. A review of thirty-seven patients. J Bone Joint Surg Am 1965;47:741–750. DOI: 10.2106/00004623-196547040-00008.

- Lenoble E, Ovadia H, Goutallier D. Wrist arthrodesis using an embedded iliac crest bone graft. J Hand Surg 1993;18(5):595–600B. DOI: 10.1016/0266-7681(93)90012-5.
- 7. Moneim MS, Pribyl CR, Garst JR. Wrist arthrodesis. Technique and functional evaluation. Clin Orthop 1997(341):23–29.
- Lee DH, Carroll RE. Wrist arthrodesis: a combined intramedullary pin and autogenous iliac crest bone graft technique. J Hand Surg 1994;19(5):733–740. DOI: 10.1016/0363-5023(94)90176-7.
- Minami A, Kato H, Iwasaki N. Total wrist arthrodesis using bowed crossed K-wires. J Hand Surg 1999;24(4):410–415. DOI: 10.1054/ JHSB.1999.0170.
- Christodoulou L, Patwardhan MS, Burke FD. Open and closed arthrodesis of the rheumatoid wrist using a modified [Stanley] Steinmann pin. J Hand Surg [Br] 1999;24(6):662–666. DOI: 10.1054/ JHSB.1999.0289.
- Hinds RM, Melamed E, O'Connell A, et al. Assessment of wrist function after simulated total wrist arthrodesis: a comparison of 6 wrist positions. Hand (N Y) 2016;11(4):464–468. DOI: 10.1177/1558944715626930.
- Houshian S, Schrøder HA. Wrist arthrodesis with the AO titanium wrist fusion plate: a consecutive series of 42 cases. J Hand Surg [Br] 2001;26(4):355–359. DOI: 10.1054/jhsb.2001.0600.
- Hayden RJ, Jebson PJ. Wrist arthrodesis. Hand Clin 2005;21(4):631–640.
   DOI: 10.1016/j.hcl.2005.08.004.
- Verdecchia N, Johnson J, Baratz M, et al. Neurologic complications in common wrist and hand surgical procedures. Orthop Rev (Pavia) 2018;10(1):7355. DOI: 10.4081/or.2018.7355.
- 15. Larsson SE. Compression arthrodesis of the wrist. Clin Orthop 1974;99:146–153. DOI: 10.1097/00003086-197403000-00018.
- Cavaliere CM, Chung KC. A systematic review of total wrist arthroplasty compared with total wrist arthrodesis for rheumatoid arthritis. Plast Reconstr Surg 2008;122(3):813–825. DOI: 10.1097/ PRS.0b013e318180ece3.
- Wei DH, Feldon P. Total wrist arthrodesis: indications and clinical outcomes. J Am Acad Orthop Surg 2017;25(1):3–11. DOI: 10.5435/ JAAOS-D-15-00424.
- Bhamra J, Bhamra K, Hindocha S, et al. The role of wrist fusion and wrist arthroplasty in rheumatoid arthritis. Curr Rheumatol Rev 2017;13(1):23–28. DOI: 10.2174/1573397111666151026223636.

